## Supplementary Fig 1: Histopathology findings of patients with elevated liver stiffness undergoing liver biopsy (n=25)

Supplementary Figure 1:

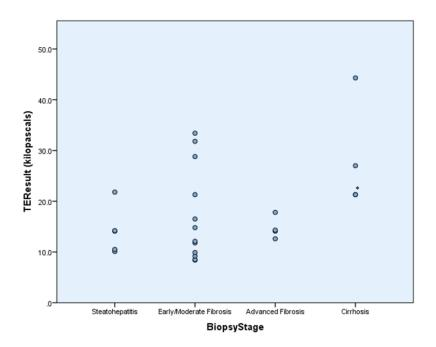

\*2 patients diagnosed with liver cirrhosis had TE readings of 21.3 kilopascals